

# Seborrheic Dermatitis: An Overview

ROBERT A. SCHWARTZ, M.D., M.P.H., CHRISTOPHER A. JANUSZ, M.D., and CAMILA K. JANNIGER, M.D.  
*University of Medicine and Dentistry at New Jersey-New Jersey Medical School, Newark, New Jersey*

Seborrheic dermatitis affects the scalp, central face, and anterior chest. In adolescents and adults, it often presents as scalp scaling (dandruff). Seborrheic dermatitis also may cause mild to marked erythema of the nasolabial fold, often with scaling. Stress can cause flare-ups. The scales are greasy, not dry, as commonly thought. An uncommon generalized form in infants may be linked to immunodeficiencies. Topical therapy primarily consists of antifungal agents and low-potency steroids. New topical calcineurin inhibitors (immunomodulators) sometimes are administered. (*Am Fam Physician* 2006;74:125-30. Copyright © 2006 American Academy of Family Physicians.)

Seborrheic dermatitis can affect patients from infancy to old age.<sup>1-3</sup> The condition most commonly occurs in infants within the first three months of life and in adults at 30 to 60 years of age. In adolescents and adults, it usually presents as scalp scaling (dandruff) or as mild to marked erythema of the nasolabial fold during times of stress or sleep deprivation. The latter type tends to affect men more often than women and often is precipitated by emotional stress. An uncommon generalized form in infants may be linked to immunodeficiencies.

Seborrheic dermatitis and pityriasis capitis (cradle cap) are common in early childhood. According to one survey of 1,116 children,<sup>4</sup> the overall age- and sex-adjusted prevalence of seborrheic dermatitis was 10 percent in boys and 9.5 percent in girls. The highest prevalence occurred in the first three months of life, decreasing rapidly by one year of age, and slowly decreasing over the next four years.<sup>4</sup> Most patients (72 percent) had minimal to mild seborrheic dermatitis. Pityriasis capitis occurred in 42 percent of the children examined (86 percent had a minimal to mild case).<sup>4</sup> Prevalence estimates for older persons are consistently higher than estimates for the general population.<sup>5</sup>

## Etiology

Despite the high prevalence of seborrheic dermatitis, little is known about its etiology. However, several factors (e.g., hormone

levels, fungal infections, nutritional deficits, neurogenic factors) are associated with the condition. The possible hormonal link may explain why the condition appears in infancy, disappears spontaneously, then reappears more prominently after puberty. A more causal link seems to exist between seborrheic dermatitis and the proliferation of *Malassezia* species (e.g., *Malassezia furfur*, *Malassezia ovalis*) found in normal dimorphic human flora.<sup>6-8</sup> Yeasts of this genus predominate and are found in seborrheic regions of the body that are rich in sebaceous lipids (e.g., head, trunk, upper back). A causal relationship is implied because of the ability to isolate *Malassezia* in patients with seborrheic dermatitis and by its therapeutic response to antifungal agents.<sup>9</sup> A similar link has been suggested in studies of patients with seborrheic dermatitis that is associated with acquired immunodeficiency syndrome (AIDS).<sup>10,11</sup> Seborrheic dermatitis also may be associated with nutritional deficiencies, but there is no firm linkage.

An altered essential fatty acid pattern may be important in the pathogenesis of infantile seborrheic dermatitis. Serum essential fatty acid patterns from 30 children with the condition suggested a transient impaired function of the delta-6 desaturase enzyme.<sup>12</sup> A neurogenic theory for the development of seborrheic dermatitis may account for its association with parkinsonism and other neurologic disorders, including postcerebrovascular accidents, epilepsy, central nervous

**SORT: KEY RECOMMENDATIONS FOR PRACTICE**

<i>Clinical recommendation</i>	<i>Evidence rating</i>	<i>References</i>
Infants with generalized seborrheic dermatitis, diarrhea, and failure to thrive should be evaluated for immunodeficiencies.	C	14
The first-line therapy for seborrheic dermatitis of the scalp should be topical steroids.	C	2, 20, 34
Topical calcineurin inhibitors (e.g., tacrolimus ointment [Protopic], pimecrolimus cream [Elidel]) are recommended for seborrheic dermatitis of the face and ears.	B	26-28
Once-daily ketoconazole (Nizoral) combined with two weeks of once-daily desonide (Desowen) is recommended for seborrheic dermatitis of the face.	B	22

*A = consistent, good-quality patient-oriented evidence; B = inconsistent or limited-quality patient-oriented evidence; C = consensus, disease-oriented evidence, usual practice, expert opinion, or case series. For information about the SORT evidence rating system, see page 17 or <http://www.aafp.org/afpsort.xml>.*

system trauma, facial nerve palsy, and syringomyelia induced by neuroleptic drugs with extrapyramidal effects.<sup>7</sup> It may be confined to the syringomyelia-affected area or to the paralyzed side in a patient with hemiplegia. However, no neurotransmitters have been identified in this context.



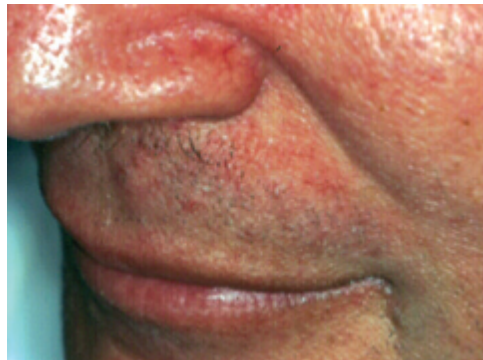

**Figure 1.** Nasolabial fold scaling and erythema from seborrheic dermatitis.



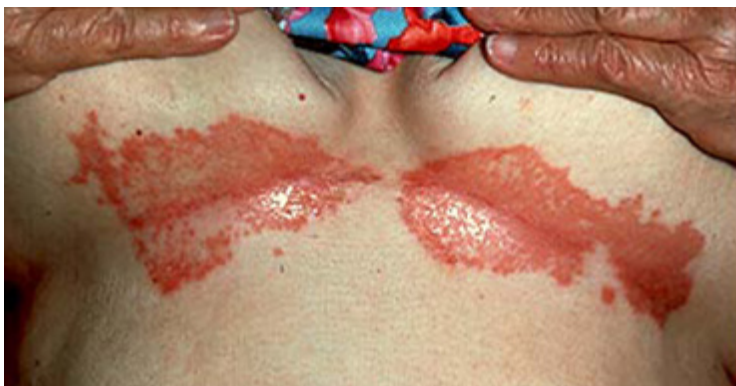

**Figure 2.** Severe persistent seborrheic dermatitis of the inframammary folds.

**Classification**

Adolescent and adult seborrheic dermatitis usually starts as mild greasy scaling of the scalp with erythema and scaling of the nasolabial folds (*Figure 1*) or the postauricular skin. The scaling often is concurrent with an oily complexion and appears in areas of increased sebaceous gland activity (e.g., auricles, beard area, eyebrows, trunk [flexure and inframammary areas; *Figure 2*]). Sometimes the central face is involved (*Figure 3*). Blepharitis, with meibomian gland occlusion and abscess formation, otitis externa, and coexistent acne vulgaris or pityriasis versicolor, may be evident.

Two types of seborrheic dermatitis may appear on the chest—a common petaloid type and a rarer pityriasiform type.<sup>2</sup> The former starts as small, reddish-brown follicular and perifollicular papules with greasy scales. These papules become patches that resemble the shape of flower petals or a medallion (medallion seborrheic dermatitis). The pityriasiform type often has generalized macules and patches that resemble extensive pityriasis rosea. These patches rarely produce an eruption so generalized that it causes erythroderma.

In infants, seborrheic dermatitis may present as thick, greasy scales on the vertex of the scalp (cradle cap).<sup>2,3</sup> The condition is not pruritic in infants, as it is in older children and adults. Typically, acute dermatitis (characterized by oozing and weeping) is absent. The scales may vary in color, appearing white, off-white, or yellow. Infants with large, dry scales often have psoriasiform seborrheic



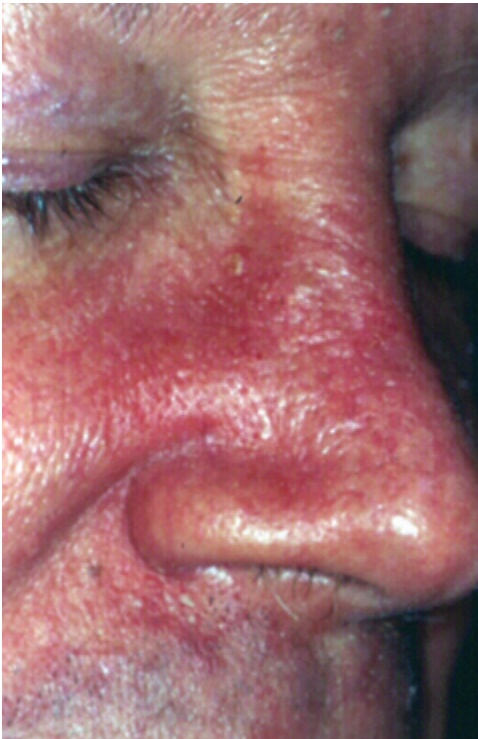

**Figure 3.** Central facial erythema from seborrheic dermatitis.

dermatitis. This presentation often is the only sign of seborrheic dermatitis in infants and usually occurs in the third or fourth week after birth. However, the scalp, central face, forehead, and ears may have fine, widespread scaling. The dermatitis may become generalized. The flexural folds may be involved, often with a cheesy exudate that manifests as a diaper dermatitis that also may become generalized. Generalized seborrheic dermatitis is uncommon in otherwise healthy children and usually is associated with immunodeficiencies. Immunocompromised children with generalized seborrheic dermatitis often have concomitant diarrhea and failure to thrive<sup>5-8</sup> (Leiner's disease); therefore, infants with these symptoms should be evaluated for immunodeficiencies.<sup>13-15</sup>

### Differential Diagnosis

A number of disorders are similar to seborrheic dermatitis (*Table 1*). One study<sup>11</sup> showed that 47 percent of patients with AIDS had recalcitrant eruptions similar to seborrheic dermatitis that may be generalized in

**TABLE 1**  
**Differential Diagnosis of Seborrheic Dermatitis**

Atopic dermatitis
Candidiasis
Dermatophytosis
Langerhans cell histiocytosis
Psoriasis
Rosacea
Systemic lupus erythematosus
Tinea infection

children and adults (*Figure 4*). Highly active antiretroviral therapy may reduce incidence in patients with AIDS.

Psoriasis vulgaris may be difficult to distinguish from seborrheic dermatitis. Psoriasis vulgaris of the scalp presents as sharply demarcated scalp plaques. Other signs of psoriasis, such as nail pitting or distal onycholysis, also may facilitate distinction.<sup>16,17</sup>

Seborrheic dermatitis also may resemble atopic dermatitis, tinea capitis, and, rarely, cutaneous lymphoma or Langerhans cell histiocytosis. Atopic dermatitis in adults characteristically appears in antecubital and popliteal fossae. Tinea capitis, tinea faciei,



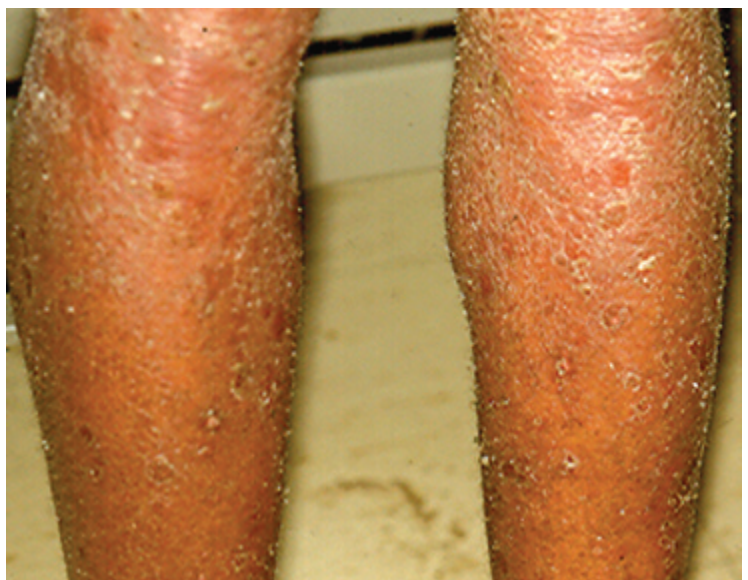

**Figure 4.** Generalized seborrheic dermatitis-like eruption associated with acquired immunodeficiency syndrome.

## Seborrheic Dermatitis

and tinea corporis may have hyphae on potassium hydroxide cytologic examination; candidiasis produces pseudohyphae. Seborrheic dermatitis of the groin may resemble dermatophytosis, psoriasis, candidiasis, and, sometimes, Langerhans cell histiocytosis. Rosacea may produce a facial erythema resembling seborrheic dermatitis. Although rosacea tends to include central facial erythema, it may involve only the forehead.

Infants may have atopic dermatitis that is prevalent in certain body areas (e.g., scalp, face, diaper areas, extensor limb surfaces), suggesting seborrheic dermatitis.<sup>18</sup> However, in infants, seborrheic dermatitis has axillary patches, lacks oozing and weeping, and lacks pruritus. The distinction is a clinical one because elevated immunoglobulin E (IgE) levels associated with atopic dermatitis

are a nonspecific finding. Rarely, infants are affected by histologic-specific scaling, seborrheic dermatitis-like eruptions on the scalp with fever, and other systemic signs of acute Langerhans cell histiocytosis (Letterer-Siwe disease). Scabetic eczema occasionally resembles widespread seborrheic dermatitis. Riboflavin, biotin, and pyridoxine deficiencies have been associated with seborrheic dermatitis-like eruptions in infants.<sup>19</sup> Concomitant disorders (e.g., psoriasis, scabetic eczema, superficial fungal infection) may complicate seborrheic dermatitis, especially in patients with AIDS.

### Histology

Skin biopsies may effectively distinguish seborrheic dermatitis from similar disorders. Seborrheic dermatitis should have neutrophils in the scale crust at the margins of follicular ostia. AIDS-associated seborrheic dermatitis more commonly presents as parakeratosis, a few individually necrotic keratinocytes within the epidermis, and plasma cells in the dermis. Yeast cells sometimes are visible within keratinocytes on special stains. If hyphae are present, dermatomycosis is the diagnosis. Shorter hyphae with spores (“spaghetti and meatball pattern”) are present with tinea versicolor.<sup>8</sup>

### Treatment

Effective therapies for seborrheic dermatitis include anti-inflammatory (immunomodulatory) agents, keratolytic agents, antifungals, and alternative medications (*Table 2*).<sup>1-3,20-37</sup>

#### ANTI-INFLAMMATORY (IMMUNOMODULATORY) AGENTS

The conventional treatment for adult seborrheic dermatitis of the scalp starts with topical steroids or a calcineurin inhibitor. These therapies may be administered as a shampoo, such as fluocinolone (Synalar), topical steroid solutions, lotions applied to the scalp, or creams applied to the skin.<sup>30,31,34-36</sup> Adults with seborrheic dermatitis typically use topical steroids once or twice daily, often in addition to a shampoo. Low-potency topical steroids may effectively treat infantile or adult seborrheic dermatitis of the flexural areas or

TABLE 2  
Therapies for Treating Seborrheic Dermatitis

Therapy	Usage
<b>Anti-inflammatory (immunomodulatory) agents</b>	
Steroid shampoo	
Fluocinolone (Synalar)	Two times per week
Topical steroids	
Fluocinolone	Daily
Betamethasone valerate lotion (Beta-Val)	Daily
Desonide cream (Desowen)	Daily
Topical calcineurin inhibitors	
Tacrolimus ointment (Protopic)*	Daily
Pimecrolimus cream (Elidel)*	Daily
<b>Keratolytics</b>	
Salicylic acid shampoo	Two times per week
Tar shampoo	Three times per week
Zinc pyrithione shampoo (also has antifungal properties)	Two times per week
<b>Antifungals</b>	
Ketoconazole shampoo (Nizoral)	Three times per week
Selenium sulfide shampoo (Selsun)	Two times per week
<b>Alternative medication</b>	
Tea tree oil shampoo	Daily

\*—Off-label use.

Information from references 1 through 3 and 20 through 37.



persistent recalcitrant seborrheic dermatitis in adults.<sup>2,20</sup> A topical azole preparation may be combined with a desonide regimen (one dose daily for two weeks) for facial seborrheic dermatitis.<sup>22</sup>

Topical calcineurin inhibitors (e.g., tacrolimus ointment [Protopic], pimecrolimus cream [Elidel]) have fungicidal and anti-inflammatory properties without the risk of cutaneous atrophy, which is associated with topical steroids.<sup>26-28</sup> Calcineurin inhibitors also are good therapies when the face and ears are affected. However, one week of daily use is necessary before benefits are apparent.

#### KERATOLYTICS

Older modalities for treating seborrheic dermatitis may have had keratolytic but not specific antifungal properties.<sup>1,2</sup> Keratolytics that are widely used to treat seborrheic dermatitis include tar, salicylic acid, and zinc pyrithione shampoos. Pyrithione zinc has nonspecific keratolytic and antifungal properties<sup>3,21</sup> and can be applied two or three times per week. Patients should leave these shampoos on the hair for at least five minutes to ensure that it reaches the scalp. Patients also may use it on other affected sites, such as the face. Infantile seborrheic dermatitis of the scalp requires a gentle approach<sup>3</sup> (e.g., a mild, nonmedicated shampoo).

#### ANTIFUNGALS

Most antifungal agents attack *Malassezia* associated with seborrheic dermatitis.<sup>1,2</sup> A once-daily ketoconazole gel preparation (Nizoral) combined with a two-week, once-daily regimen of desonide (Desowen), may be useful for facial seborrheic dermatitis.<sup>22</sup> Shampoos containing selenium sulfide (Selsun) or an azole often are used.<sup>1,2,20,21</sup> These shampoos can be applied two or three times per week. Ketoconazole (cream or foaming gel)<sup>31,32</sup> and oral terbinafine (Lamisil) also may be beneficial.<sup>23</sup> Other topical antifungal agents include ciclopirox (Loprox)<sup>33,36</sup> and fluconazole (Diflucan).<sup>29</sup> Patients also may use a 2% ketoconazole or a fluconazole shampoo.<sup>29,30,35</sup> Some azoles (e.g., itraconazole [Sporanox], ketoconazole) also have anti-inflammatory properties.<sup>37</sup>

#### ALTERNATIVE MEDICATIONS

Natural therapies are becoming increasingly popular. Tea tree oil (*Melaleuca* oil) is an essential oil from a shrub native to Australia. The therapy appears to be effective and well tolerated when used daily as a 5% shampoo.<sup>25</sup>

#### The Authors

ROBERT A. SCHWARTZ M.D., M.P.H., is professor and head of dermatology and professor of medicine, pediatrics, pathology, and preventive medicine and community health at the University of Medicine and Dentistry of New Jersey (UMDNJ)-New Jersey Medical School, Newark. He received a medical degree from New York Medical College in Manhattan and completed a residency at the University of Cincinnati College of Medicine, Ohio, and at Roswell Park Cancer Institute, Buffalo, N.Y. He is a member of *American Family Physician's* editorial advisory board.

CHRISTOPHER A. JANUSZ, M.D., is resident physician at New York Medical College. He received a medical degree from Jagiellonian University School of Medicine in Cracow, Poland.

CAMILA K. JANNIGER, M.D., is clinical professor and chief of pediatric dermatology and geriatric dermatology at the UMDNJ-New Jersey Medical School. She received a medical degree from the Medical Academy of Warsaw in Poland. Dr. Janniger completed an internship at the Albert Einstein College of Medicine of the Yeshiva University's Montefiore Medical Center, Bronx, N.Y., and a dermatology residency at the UMDNJ-New Jersey Medical School.

*Address correspondence to Robert A. Schwartz, M.D., M.P.H., UMDNJ-New Jersey Medical School, Dept. of Dermatology, 185 S. Orange Ave., Newark, NJ 07103 (e-mail: roschwar@cal.berkeley.edu). Reprints are not available from the authors.*

The authors dedicate this paper to Decio Cerimele, M.D., professor and chair of dermatology at the University of Sassari in Italy, and to Francesca Cerimele, M.D., University of Alabama Huntsville Family Medicine Residency.

Author disclosure: Nothing to disclose.

#### REFERENCES

1. Gupta AK, Madzia SE, Batra R. Etiology and management of seborrheic dermatitis. *Dermatology* 2004; 208:89-93.
2. Janniger CK, Schwartz RA. Seborrheic dermatitis [Published correction appears in *Am Fam Physician* 1995;52:782]. *Am Fam Physician* 1995;52:149-55, 159-60.
3. Janniger CK. Infantile seborrheic dermatitis: an approach to cradle cap. *Cutis* 1993;51:233-5.
4. Foley P, Zuo Y, Plunkett A, Merlin K, Marks R. The frequency of common skin conditions in preschool-aged children in Australia: seborrheic dermatitis and pityriasis capitis (cradle cap). *Arch Dermatol* 2003;139:318-22.

5. Mastrolonardo M, Diaferio A, Vendemiale G, Lopalco P. Seborrheic dermatitis in the elderly: inferences on the possible role of disability and loss of self-sufficiency. *Acta Derm Venereol* 2004;84:285-7.
6. Mastrolonardo M, Diaferio A, Logrosino G. Seborrheic dermatitis, increased sebum excretion, and Parkinson's disease: a survey of (im)possible links. *Med Hypotheses* 2003;60:907-11.
7. Piérard GE. Seborrheic dermatitis today, gone tomorrow? The link between the biocene and treatment. *Dermatology* 2003;206:187-8.
8. Schwartz RA. Superficial fungal infections. *Lancet* 2004;364:1173-82.
9. Heng MC, Henderson CL, Barker DC, Haberfelde G. Correlation of *Pityosporum ovale* density with clinical severity of seborrheic dermatitis as assessed by a simplified technique. *J Am Acad Dermatol* 1990;23:82-6.
10. Dunic I, Vesic S, Jevtovic DJ. Oral candidiasis and seborrheic dermatitis in HIV-infected patients on highly active antiretroviral therapy. *HIV Med* 2004;5:50-4.
11. Wiwanitkit V. Prevalence of dermatological disorders in Thai HIV-infected patients correlated with different CD4 lymphocyte count statuses: a note on 120 cases. *Int J Dermatol* 2004;43:265-8.
12. Tolleson A, Frithz A, Berg A, Karlman G. Essential fatty acids in infantile seborrheic dermatitis. *J Am Acad Dermatol* 1993;28:957-61.
13. Sonea MJ, Moroz BE, Reece ER. Leiner's disease associated with diminished third component of complement. *Pediatr Dermatol* 1987;4:105-7.
14. Jacobs JC, Miller ME. Fatal familial Leiner's disease: a deficiency of the opsonic activity of serum complement. *Pediatrics* 1972;49:225-32.
15. Miller ME. Phagocyte function in the neonate: selected aspects. *Pediatrics* 1979;64(5 pt 2 suppl):S709-12.
16. Kaszuba A, Schwartz RA, Seneczko F. Diagnosis, clinical types and treatment of psoriasis. *Nowa Klinika* 2001;8:762-8.
17. Janniger CK, Schwartz RA, Musumeci ML, Tedeschi A, Mirona B, Micali G. Infantile psoriasis. *Cutis* 2005;76:173-7.
18. Turner D, Schwartz RA. Atopic dermatitis: a clinical challenge. *Acta Dermatovenereol Alp Panonica Adriat* [in press].
19. Brenner S, Horwitz C. Possible nutrient mediators in psoriasis and seborrheic dermatitis. II. Nutrient mediators: essential fatty acids; vitamins A, E and D; vitamins B1, B2, B6, niacin and biotin; vitamin C selenium; zinc; iron. *World Rev Nutr Diet* 1988;55:165-82.
20. Faergemann J. Seborrheic dermatitis and *Pityosporum orbiculare*: treatment of seborrheic dermatitis of the scalp with miconazole-hydrocortisone (Daktacort), miconazole and hydrocortisone. *Brit J Dermatol* 1986;114:695-700.
21. Piérard-Franchimont C, Goffin V, Decroix J, Piérard GE. A multicenter randomized trial of ketoconazole 2% and zinc pyrithione 1% shampoos in severe dandruff and seborrheic dermatitis. *Skin Pharmacol Appl Skin Physiol* 2002;15:434-41.
22. Piérard-Franchimont C, Piérard GE. A double-blind placebo-controlled study of ketoconazole + desonide gel combination in the treatment of facial seborrheic dermatitis. *Dermatology* 2002;204:344-7.
23. Cassano N, Amoroso A, Loconsole F, Vena GA. Oral terbinafine for the treatment of seborrheic dermatitis in adults. *Int J Dermatol* 2002;41:821-2.
24. Taieb A, Legrain V, Palmier C, Lejean S, Six M, Maleville J. Topical ketoconazole for infantile seborrheic dermatitis. *Dermatologica* 1990;181:26-32.
25. Satchell AC, Saurajen A, Bell C, Barnetson RS. Treatment of dandruff with 5% tea tree oil shampoo. *J Am Acad Dermatol* 2002;47:852-5.
26. Meshkinpour A, Sun J, Weinstein G. An open pilot study using tacrolimus ointment in the treatment of seborrheic dermatitis. *J Am Acad Dermatol* 2003;49:145-7.
27. Szepletowski J. Pimecrolimus: a new treatment for seborrheic dermatitis. *J Eur Acad Dermatol Venereol* [in press].
28. Rigopoulos D, Ioannides D, Kalogeromitros D, Gregoriou S, Katsambas A. Pimecrolimus cream 1% vs. betamethasone 17-valerate 0.1% cream in the treatment of seborrheic dermatitis. A randomized open-label clinical trial. *Br J Dermatol* 2004;151:1071-5.
29. Rigopoulos D, Katsambas A, Antoniou C, Theocharis S, Stratigos J. Facial seborrheic dermatitis treated with fluconazole 2% shampoo. *Int J Dermatol* 1994;33:136-7.
30. Squire RA, Goode K. A randomized, single-blind, single-centre clinical trial to evaluate comparative clinical efficacy of shampoos containing ciclopirox olamine (1.5%) and salicylic acid (3%), or ketoconazole (2%, Nizoral) for the treatment of dandruff/seborrheic dermatitis. *J Dermatolog Treat* 2002;13:51-60.
31. Chosidow O, Maurette C, Dupuy P. Randomized, open-labeled, non-inferiority study between ciclopirox-olamine 1% cream and ketoconazole 2% foaming gel in mild to moderate facial seborrheic dermatitis. *Dermatology* 2003;206:233-40.
32. Dreno B, Chosidow O, Revuz J, Moysé D, for the Study Investigator Group. Lithium gluconate 8% vs ketoconazole 2% in the treatment of seborrheic dermatitis: a multicentre, randomized study. *Br J Dermatol* 2003;148:1230-6.
33. Baysal V, Yildirim M, Ozcanli C, Ceyhan AM. Itraconazole in the treatment of seborrheic dermatitis: a new treatment modality. *Int J Dermatol* 2004;43:63-6.
34. Milani M, Antonio Di Molfetta S, Gramazio R, Fiorella C, Frisario C, Fuzio E, et al. Efficacy of betamethasone valerate 0.1% thermophobic foam in seborrheic dermatitis of the scalp: an open-label, multicentre, prospective trial on 180 patients. *Curr Med Res Opin* 2003;19:342-5.
35. Zeharia A, Mimouni M, Fogel D. Treatment of bifonazole shampoo for scalp seborrhea in infants and young children. *Pediatr Dermatol* 1996;13:151-3.
36. Lebowhl M, Plott T. Safety and efficacy of ciclopirox 1% shampoo for the treatment of seborrheic dermatitis of the scalp in the U.S. population: results of a double-blind, vehicle-controlled trial. *Int J Dermatol* 2004;43(suppl 1):S17-20.
37. Reichrath J. Antimycotics: why are they effective in the treatment of seborrheic dermatitis? *Dermatology* 2004;208:174-5.